

Correction

Correction: Lichterfeld et al. Porcine Nose Atrophy Assessed by Automatic Imaging and Detection of *Bordetella bronchiseptica* and Other Respiratory Pathogens in Lung and Nose. *Animals* 2024, 14, 3113

Hanna Lichterfeld ¹, Sara Trittmacher ¹, Kathrin Gerdes ¹, Kathrin Schmies ¹, Joaquín Miguel ², Irene Galé ², Alba Puigredon Fontanet ², Isaac Ballarà ², Krista Marie Tenbrink ³ and Isabel Hennig-Pauka ^{1,*} 

¹ Field Station for Epidemiology, University of Veterinary Medicine Hannover, Foundation, 49456 Bakum, Germany; sara.trittmacher@gmx.de (S.T.); kathrin.gerdes@tiho-hannover.de (K.G.); info-bakum@tiho-hannover.de (K.S.)

² HIPRA, 17170 Amer, Spain

³ HIPRA Deutschland GmbH, 40211 Düsseldorf, Germany

* Correspondence: isabel.hennig-pauka@tiho-hannover.de

Error in Figure

In the original publication [1], there was a mistake in Figure 8. Detection of *B. bronchiseptica* in the nose and the lower respiratory tract ($n = 121$) as published. The depiction of the x-axis and the depiction of the columns were wrong. The corrected Figure 8 appears below. The authors state that the scientific conclusions are unaffected. This correction was approved by the Academic Editor. The original publication has also been updated.

Proportion of pigs positive for
B. bronchiseptica (%)

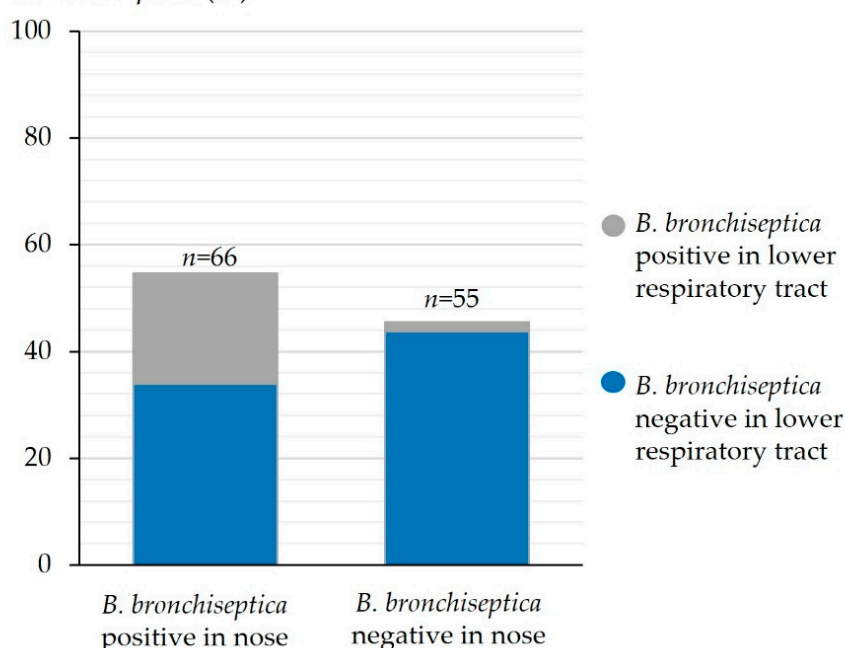

Figure 8. Detection of *B. bronchiseptica* in the nose and the lower respiratory tract ($n = 121$).



Received: 19 June 2025

Accepted: 17 July 2025

Published: 22 July 2025

Citation: Lichterfeld, H.; Trittmacher, S.; Gerdes, K.; Schmies, K.; Miguel, J.; Galé, I.; Puigredon Fontanet, A.; Ballarà, I.; Tenbrink, K.M.; Hennig-Pauka, I. Correction: Lichterfeld et al. Porcine Nose Atrophy Assessed by Automatic Imaging and Detection of *Bordetella bronchiseptica* and Other Respiratory Pathogens in Lung and Nose. *Animals* 2024, 14, 3113. *Animals* 2025, 15, 2160. <https://doi.org/10.3390/ani15152160>

Copyright: © 2025 by the authors. Licensee MDPI, Basel, Switzerland. This article is an open access article distributed under the terms and conditions of the Creative Commons Attribution (CC BY) license (<https://creativecommons.org/licenses/by/4.0/>).

Reference

1. Lichterfeld, H.; Trittmacher, S.; Gerdes, K.; Schmies, K.; Miguel, J.; Galé, I.; Puigredon Fontanet, A.; Ballarà, I.; Tenbrink, K.M.; Hennig-Pauka, I. Porcine Nose Atrophy Assessed by Automatic Imaging and Detection of *Bordetella bronchiseptica* and Other Respiratory Pathogens in Lung and Nose. *Animals* **2024**, *14*, 3113. [[CrossRef](#)] [[PubMed](#)]

Disclaimer/Publisher's Note: The statements, opinions and data contained in all publications are solely those of the individual author(s) and contributor(s) and not of MDPI and/or the editor(s). MDPI and/or the editor(s) disclaim responsibility for any injury to people or property resulting from any ideas, methods, instructions or products referred to in the content.